

Evaluation of Breast Masses by Sonomammography and X-ray Mammography in Correlation with Histopathological Findings

¹Namita S Chandak, ²Rajasbala Dhande

ABSTRACT

Introduction: Breast lumps are common presenting complaints in the female surgical outpatient department, which are due to varied breast pathologies. Breast infection most commonly affects women aged 18 to 50 years; in this age group, it can be divided into lactational and nonlactational infections. The process can affect the skin overlying the breast, where it can be a primary event, or it may be secondary to a lesion, such as sebaceous cyst or hidradenitis suppurativa.

Aim: The aim of this article was to find out sonographic features of benign and malignant masses and correlate X-ray mammography and sonographic findings with histopathology with classification of all breast lesions according to the breast imaging reporting and data system final assessment categories (BI-RADS) (mammography).

Materials and methods: This was a prospective diagnostic study conducted on 50 female patients from September 2015 to August 2016 in the Department of Radiodiagnosis in a tertiary care hospital.

Results: In benign lesion, 24 (48%) of the patients had fibroadenoma, 2% intraductal papilloma, and 1 (2%) each had galactocele and tubercular abscess; in malignant lesion, 23 (46%) had ductal malignancy.

Conclusion: The ultrasound features are helpful in differentiating benign from malignant masses. Classification of the lesions according to BI-RADS helps to improve the management of lesions.

Keywords: Breast masses, Correlation, Mammography, Ultrasonography.

How to cite this article: Chandak NS, Dhande R. Evaluation of Breast Masses by Sonomammography and X-ray Mammography in Correlation with Histopathological Findings. *Int J Recent Surg Med Sci* 2017;3(1):3-6.

Source of support: Nil

Conflict of interest: None

¹Resident, ²Professor

^{1,2}Department of Radiodiagnosis, Jawaharlal Nehru Medical College, Wardha, Maharashtra, India

Corresponding Author: Namita S Chandak, Resident Department of Radiodiagnosis, Jawaharlal Nehru Medical College, Wardha, Maharashtra, India, Phone: +919881675449 e-mail: chandaknamita76@gmail.com

INTRODUCTION

Breast lumps are common presenting complaints in the female surgical outpatient department, which are due to varied breast pathologies. Breast infection most commonly affects women aged 18 to 50 years; in this age group, it can be divided into lactational and non-lactational infections. The process can affect the skin overlying the breast, where it can be a primary event, or it may be secondary to a lesion, such as sebaceous cyst or hidradenitis suppurativa.^{1,2}

Breast masses can be broadly classified as benign or malignant. Common causes of a benign breast mass include fibrocystic disease, fibroadenoma, cyst, galactocele, and abscess. Malignant breast disease encompasses many histologic types that include infiltrating ductal or lobular carcinoma and *in situ* ductal or lobular carcinoma. The main concern of many women presenting with a breast mass is the likelihood of cancer; however, most breast masses are benign.

In our study, an attempt is made to evaluate various breast masses using ultrasonography (USG) and mammography and histopathological correlation separately or in combination, to describe suitable indications, advantages, and limitations of each technique and differentiate the benign breast lesions from the malignant ones.

MATERIALS AND METHODS

This was a prospective analytical study done from September 2015 to August 2016 in the Department of Radiodiagnosis in a tertiary care hospital. All patients with palpable breast lump, patients who were screened for lump, and all cases of nipple discharge were included in the study.

Exclusion Criteria

Patients who did not undergo sonography, extremely painful breast mass, fungating mass, and patient with bleeding dyscrasia were excluded.

RESULTS

In this study, totally 50 patients complaining of breast mass in one or both breasts were examined clinically and evaluated with USG and mammography. All patients

Table 1: Distribution of breast masses according to mammographic BI-RADS classification

BI-RADS	Lesions
Normal	0 (0%)
Benign	27 (100%)
Probably benign	0 (0%)
Suspicious abnormalities	0 (0%)
Highly suggestive of malignancy	23 (100%)
Total	50 (100%)

were abnormal and categorized according to the pathology and breast imaging reporting and data system final assessment categories (BI-RADS) classification (Table 1). Patients were in the age range of 11 to 70 years, with a mean of 38.54 years. It was found that the most benign lesions were seen in the younger age group (1st–2nd decades) as compared with that of the malignant lesions (3rd–7th decades). The mean age of the patients with benign lesions is 31.60 years, which is lower, and the mean age for malignant lesions is 47.36 years, which is higher. In the present study, most of the lesions ([19/50] and [21/50]) are located in the upper outer quadrant and

upper inner quadrant respectively. About 78.26% of the malignant lesions were markedly hypoechoic (Graph 1). Smooth margins were noted in 92% of the benign lesions, which are more than findings of Cole-Beuglet et al,³ where 75% of benign lesions showed smooth margins (Graph 2). In the present study, 92% of the benign lesions showed posterior enhancement (Graph 3). The lesions were confirmed on histopathology (fine-needle aspiration cytology) (Graph 4), where maximum number of cases came out to be fibroadenoma. Few of the cases from our study are described (Figs 1 to 4).

DISCUSSION

The USG and mammography play an integral part in the evaluation and treatment of breast masses. These advances have allowed better delineation of various descriptive characteristics of breast masses.

The present study was conducted in the Department of Radiodiagnosis, which characterized 50 breast lumps in 50 female patients.



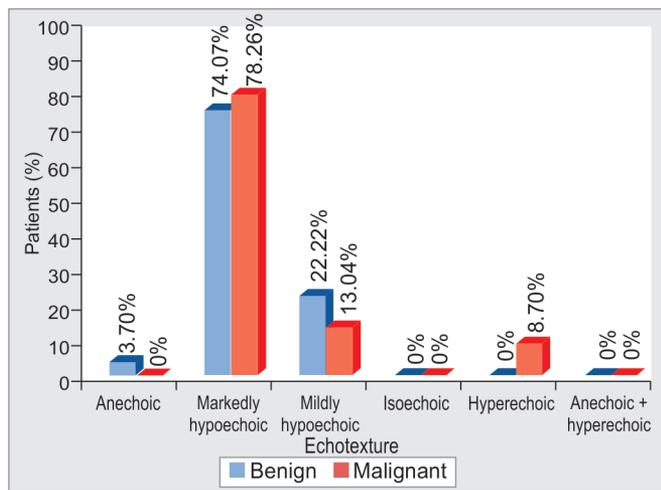

Graph 1: Distribution of lesions based on echotexture



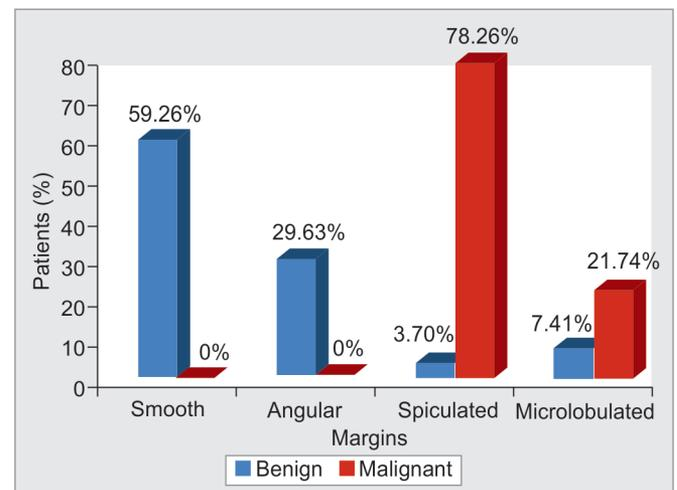

Graph 2: Distribution of lesions based on margins



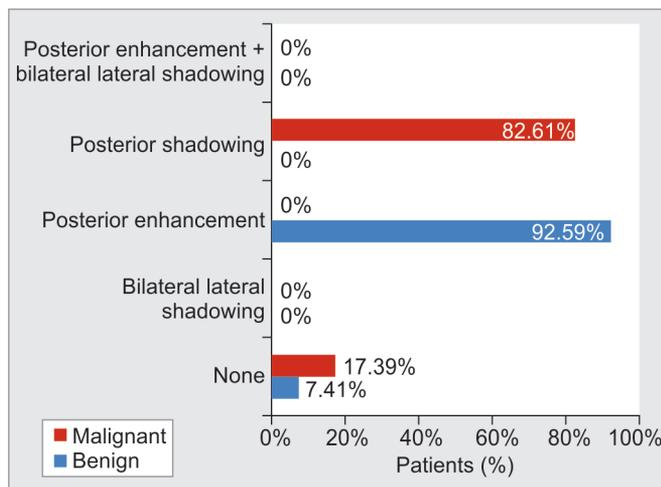

Graph 3: Distribution of lesions based on retrotumoral acoustic phenomenon



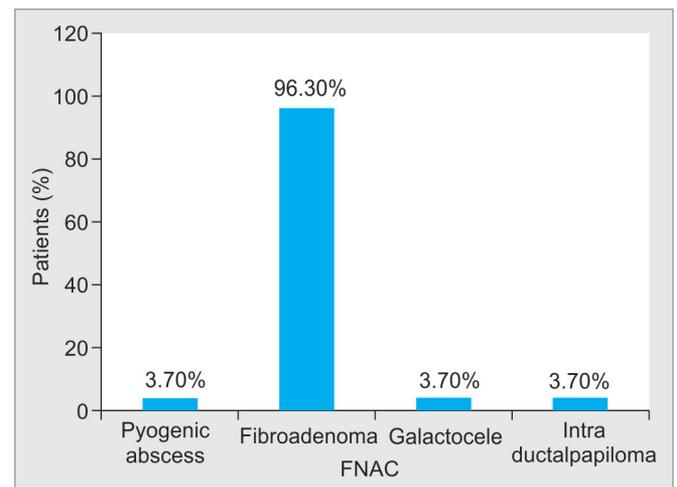

Graph 4: Distribution of specific type of pathological diagnosis

Age

The present study included the patients in the age group of 11 to 70 years, with a mean of 38.54 years. It was found that the most benign lesions were seen in the younger age group (1st–2nd decades) as compared with that of the malignant lesions (3rd–7th decades).

The mean age of the patients with benign lesions is 31.60 years, which is lower, and the mean age for malignant lesions is 47.36 years, which is higher. This finding is similar to the study by Skaane and Engedal⁴ who found the mean age of 39 years (18–81 years) for benign and 64 years (28–88 years) for malignant lesions.

Similar results were found by Naz and Malik,⁵ who concluded that the predominance of benign lesions in young patients ranges between 15 and 30 years and malignant lesions in older patients above 50 years.

In the present study, the youngest patient to have a malignancy was 31 years of age, whereas the oldest patient to have a benign lesion was 60 years of age. This finding is similar to the study by Huges and Courtney,⁶ who found that breast cancer is uncommon below the age of 35 years, the incidence increasing rapidly between the ages of 35 and 50; a slight bimodal trend in the age distribution has been observed with a dip in incidence at the time of menopause; breast cancer occurs a decade earlier in Indian women than in Western women. The mean age of occurrence is 42 years in India as compared with 53 years in White women.

Examination Findings

Location of the Lump

In the present study, most of the lesions ([19/50] and [21/50]) are located in the upper outer quadrant and

upper inner quadrant, which is similar to a study by Singh et al,⁷ who concluded that 54% of the lumps were present in the outer upper quadrant of the breast.

MARKED HYPOECHOGENICITY

Markedly hypoechoic lesions should be defined as less echogenic than the relatively homogeneous medium-level echogenicity of the surrounding fat. More useful information can be gained by comparing lesion echogenicity to a structure that has an echogenicity near the middle of the gray-scale spectrum. In the breast, periductal elastic tissue, terminal ductal lobular units, and fat have an echogenicity near the medial of the gray-scale spectrum. Of these, fat is uniformly present in all patients; therefore, fat is the tissue against which the echogenicity of solid lesions can most consistently be compared from patient to patient.

In the present study, 78.26% of the malignant lesions were markedly hypoechoic. Similarly, Stavros et al⁸ found that two-thirds of the malignant lesions (66.66%) were markedly hypoechoic compared with fat.

It was concluded that even though marked hypoechoic is a worrisome finding for malignancy, isoechoic/mild hypoechoic are not necessarily reassuring and should be considered as indeterminate findings. Chao et al⁹ found 60% of the malignant lesions to be markedly hypoechoic and Hong et al¹⁰ found 62% of the malignant lesions to be markedly hypoechoic.

Skaane and Engedal⁴ and Popli¹¹ in their studies have mentioned marked hypoechoic as a feature of malignancy.



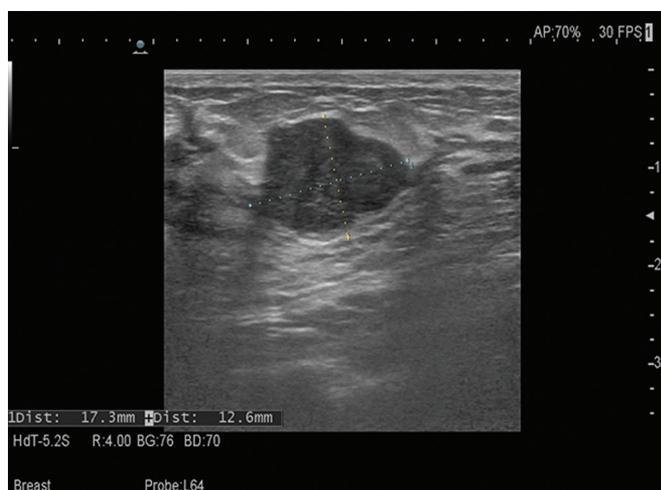

Fig. 1: A 45-year-old female came for USG; transverse USG image reveals a typical larger transverse than anteroposterior diameter, homogeneous echotexture, and a posterior enhancement

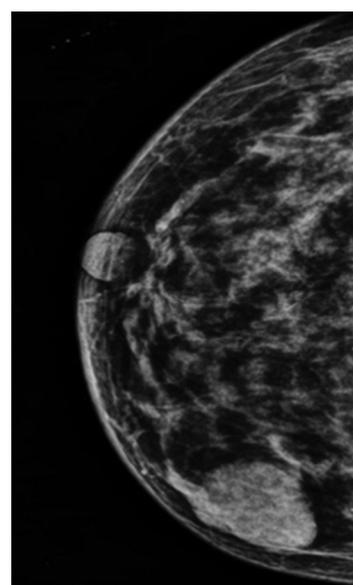

Fig. 2: A 45-year-old female came for screening mammogram; mammogram shows well-defined, smooth, marginated, rounded soft tissue density radiopacity in lower outer quadrant

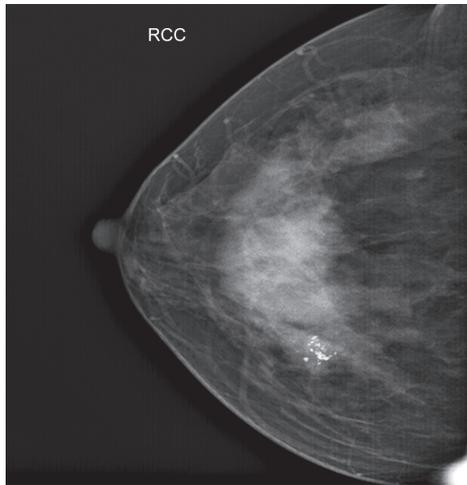

Fig. 3: A 52-year-old woman with no personal or family history of cancer; mammogram showed a well-circumscribed mass with microcalcifications

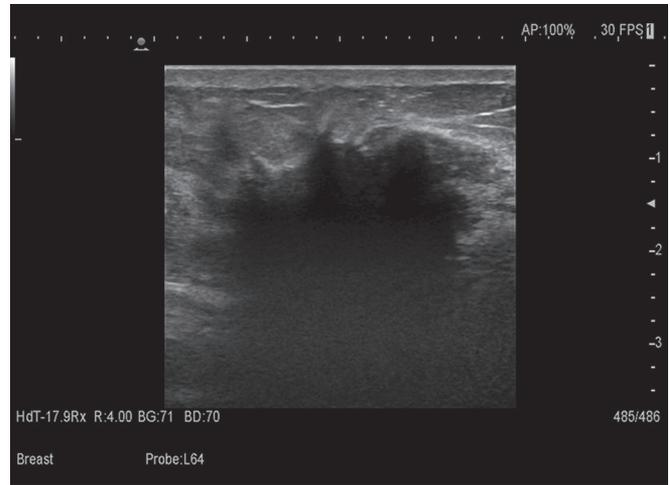

Fig. 4: Malignant lesions. Transverse scan USG shows a typical malignant lesion, i.e., taller than wide, with hypoechoic echotexture with irregular spiculated margins

GRAY-SCALE SONOGRAPHIC CRITERIA FOR BENIGNITY

Smooth Margins

In the present study, smooth margins were noted in 92% of the benign lesions, which is more than the findings of Cole-Beuglet et al,³ where 75% of benign lesions showed smooth margins.

POSTERIOR ENHANCEMENT

In the present study, 92% of the benign lesions showed posterior enhancement, which is similar to the study by Chao et al,⁹ who found 44% benign lesions to show posterior enhancement.

Harper and Kelly-Fry¹² found that the lesions to show posterior enhancement were more in favor of benignancy.

CONCLUSION

The ultrasound features are helpful in differentiating benign from malignant masses. Ellipsoid shape, wider than taller, and posterior enhancement with lateral edge shadowing are good predictors of benignity, whereas smooth margins is a poor predictor.

Microcalcification and spiculation/angular margins: Microlobulations are good predictors of malignancy, whereas posterior enhancement is a poor predictor. Classification of the lesions according to BI-RADS helps to improve the management of lesions.

CLINICAL SIGNIFICANCE

Classification of the lesions according to BI-RADS classification helps to improve the management of lesions.

REFERENCES

1. Dixon JM. ABC of breast diseases. Breast infection. *BMJ* 1994 Oct;309 (6959):946-949.
2. Dixon JM. Outpatient treatment of non-lactational breast abscesses. *Br J Surg* 1992 Jan;79(1):56-57.
3. Cole-Beuglet C, Soriano RZ, Kurtz AB, Goldberg BB. Fibroadenoma of the breast: sonomammography correlated with pathology in 122 patients. *AJR Am J Roentgenol* 1983 Feb;140(2):369-375.
4. Skaane P, Engedal K. Analysis of sonographic features in the differentiation of fibroadenoma and invasive ductal carcinoma. *AJR Am J Roentgenol* 1998 Jan;170(1):109-114.
5. Naz N, Malik K. Different appearances of breast masses on high frequency ultrasound *PakJSurg* 2012;28(1): 65-69.
6. Hughes LE, Courtney SP. Follow up of patients with breast cancer. *Br Med J* 1985 Apr;290(6477):1229-1230.
7. Singh K, Azad T, Gupta DG. The accuracy of ultrasound in diagnosis of palpable breast lumps. *JK Sci* 2008 Oct-Dec; 10(4):186-188.
8. Stavros AT, Thickman D, Rapp CL, Dennis MA, Parker SH, Sisney GA. Solid breast nodules: use of sonography to distinguish between benign and malignant lesions. *Radiology* 1995 Jul;196(1):123-134.
9. Chao TC, Lo YF, Chen SC, Chen MF. Prospective sonographic study of 3093 breast tumors. *J Ultrasound Med* 1999 May;18(5):363-370.
10. Hong AS, Rosen EL, Soo MS, Baker JA. BI-RADS for sonography: positive and negative predictive values of sonographic features. *AJR Am J Roentgenol* 2005 Apr;184(4): 1260-1265.
11. Popli MB. Pictorial essay: sonographic differentiation of solid breast lesions. *Indian J Radiol Imaging* 2002 Apr-Jun;12(2):275-279.
12. Harper AP, Kelly-Fry E. Ultrasound visualization of the breast in symptomatic patients. *Radiology* 1980 Nov;137(2): 465-469.